

Table 27.1

Copyright © McGraw-Hill Education. Permission required for reproduction or display.

| TABLE 27.1 The External and Internal Genitalia | |
|--|--|
| External Genitalia | Internal Genitalia |
| Male | |
| Penis | Testes (s., <i>testis</i>) |
| Scrotum | Epididymides (s., <i>epididymis</i>) |
| | Ductus deferentes (s., <i>ductus deferens</i>) |
| | Seminal vesicles |
| | Prostate |
| | Bulbourethral glands |
| Female | |
| Mons pubis | Ovaries |
| Labia majora (s., <i>labium majus</i>) | Uterine tubes |
| Labia minora (s., <i>labium minus</i>) | Uterus |
| Clitoris | Vagina |
| Vaginal orifice | |
| Vestibular bulbs | |
| Vestibular glands | |
| Paraurethral glands | |

1

Fig. 27.2

Copyright © McGraw-Hill Education. Permission required for reproduction or display.



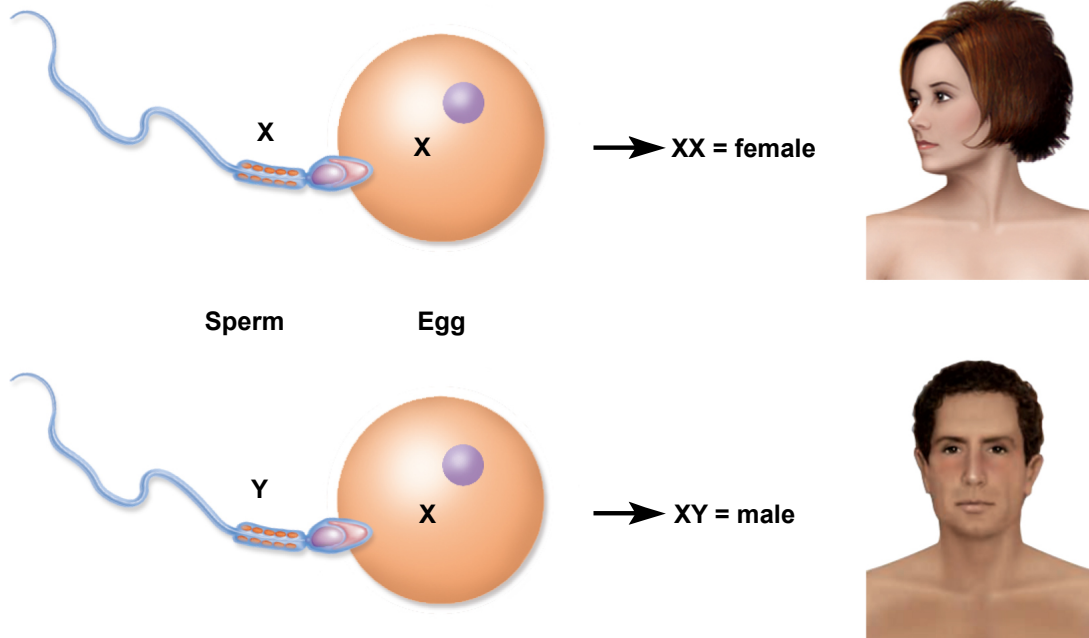

2

Fig. 27.3

Copyright © McGraw-Hill Education. Permission required for reproduction or display.



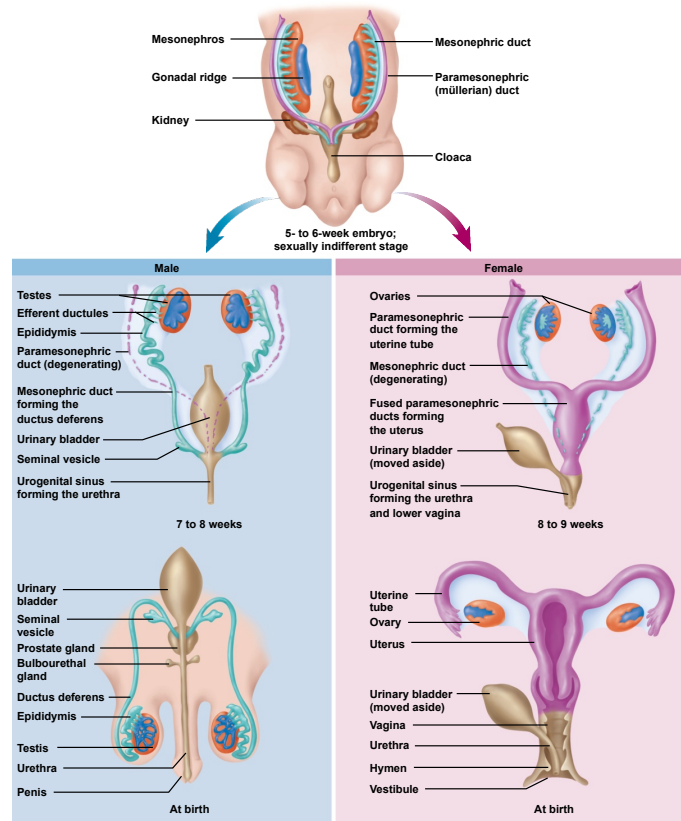

3

Fig. 27.4

Copyright © McGraw-Hill Education. Permission required for reproduction or display.



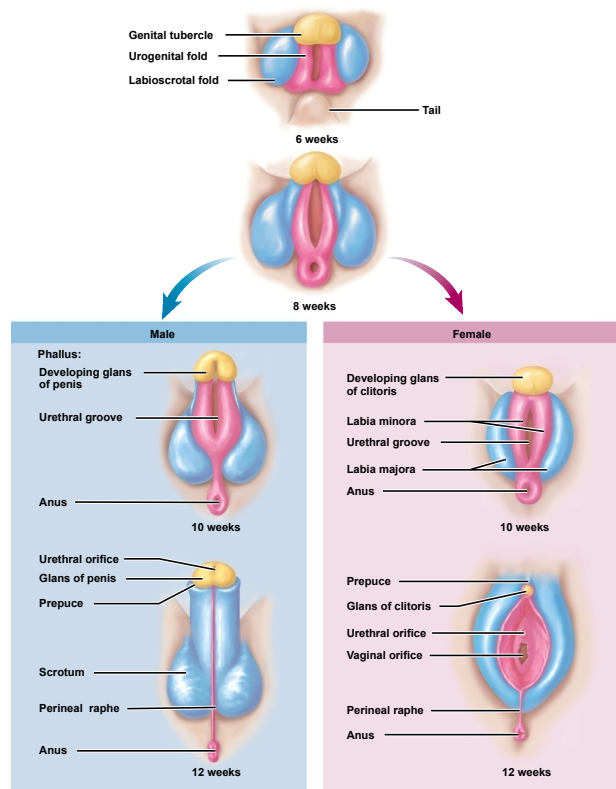

4

Fig. 27.5



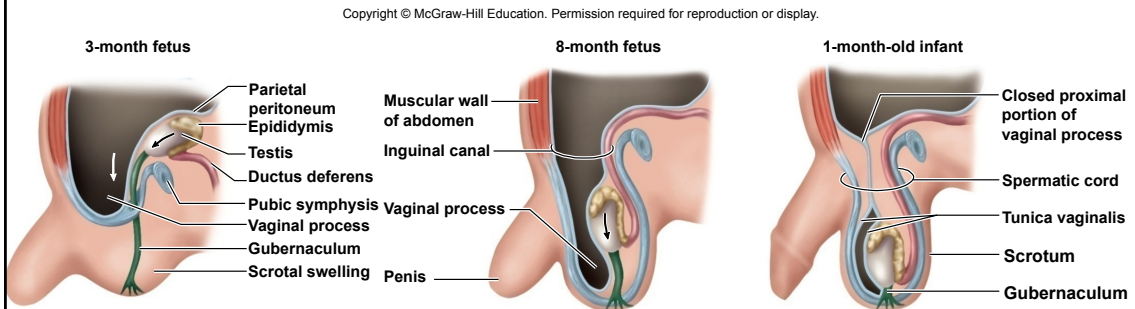

5

Fig. 27.6



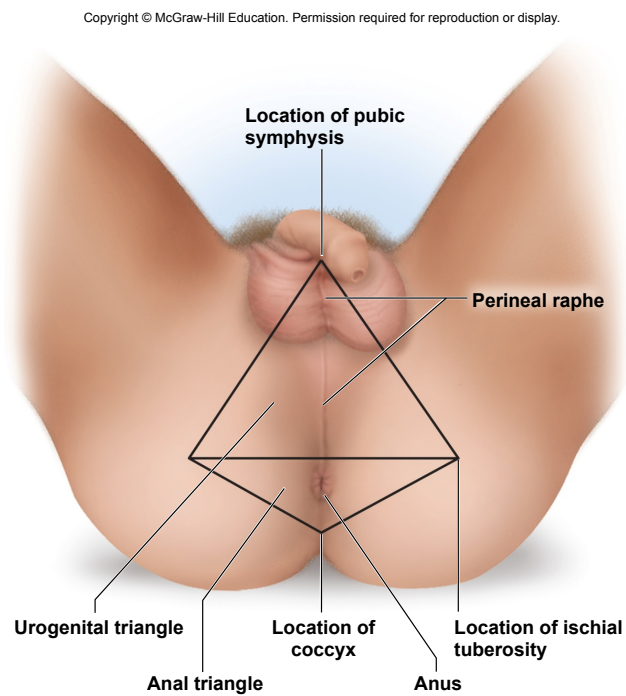

6

Fig. 27.7

Copyright © McGraw-Hill Education. Permission required for reproduction or display.



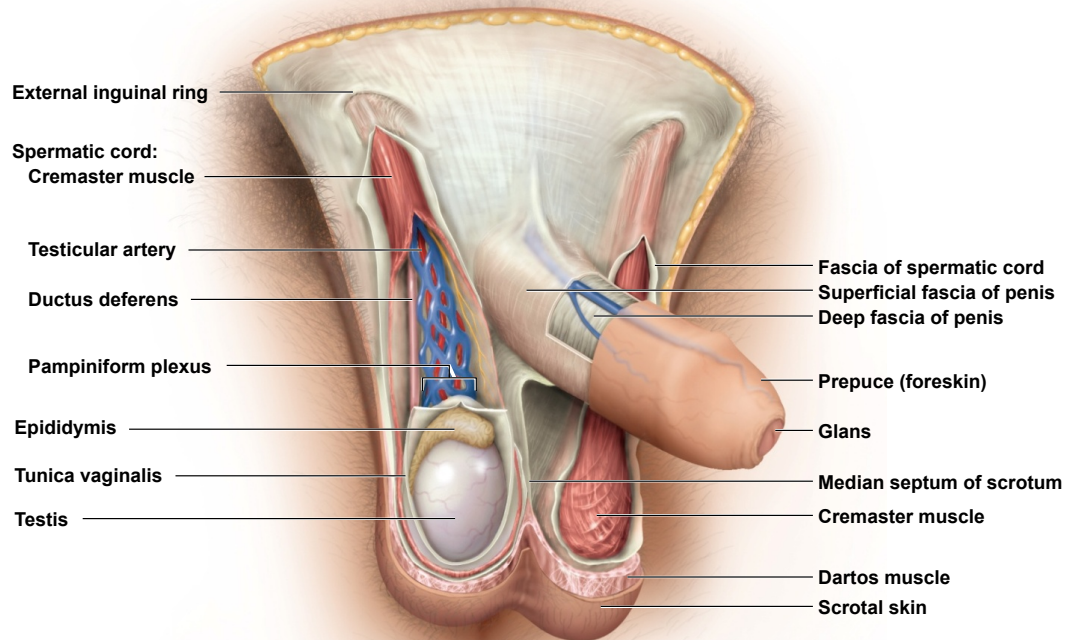

7

Fig. 27.8

Copyright © McGraw-Hill Education. Permission required for reproduction or display.



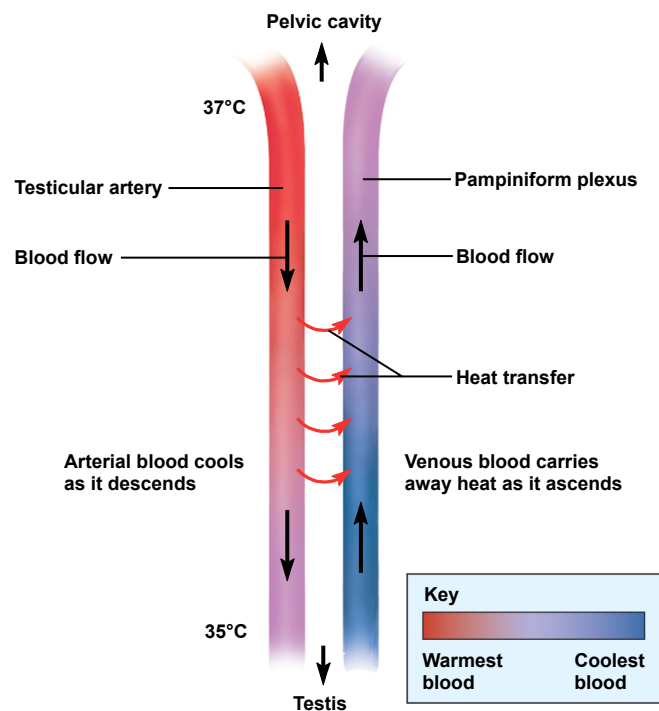

8

Fig. 27.9

Copyright © McGraw-Hill Education. Permission required for reproduction or display.

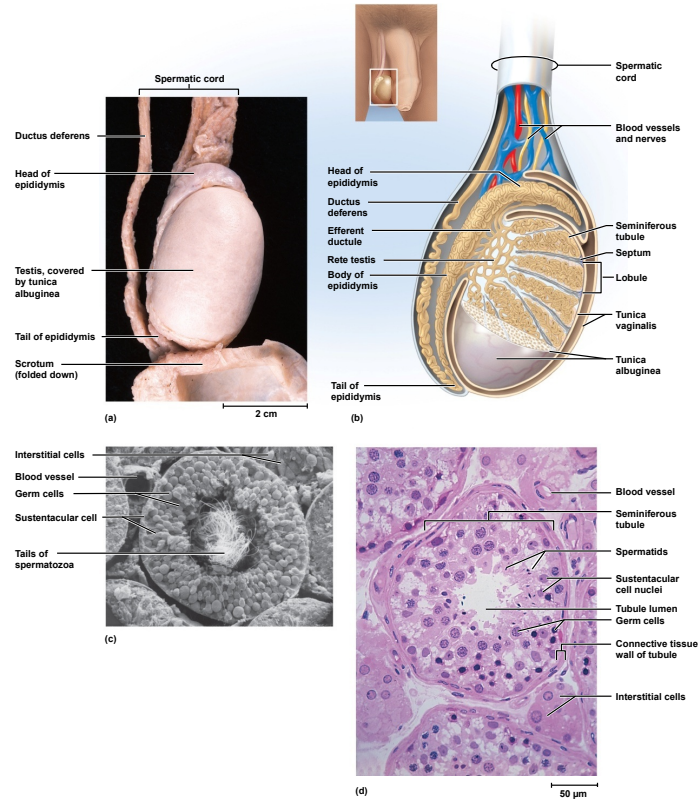

a: ©McGraw-Hill Education/Dennis Strete; c: ©Dr. Kessel & Dr. Kardon/Tissues and Organs/Visuals Unlimited, Inc.; d: ©Ed Reschke

9

Fig. 27.10

Copyright © McGraw-Hill Education. Permission required for reproduction or display.



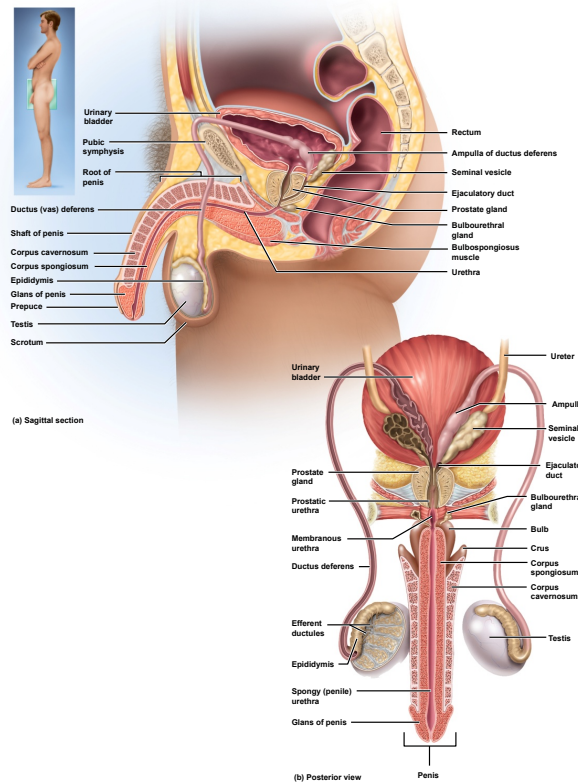

10

Fig. 27.11

Copyright © McGraw-Hill Education. Permission required for reproduction or display.



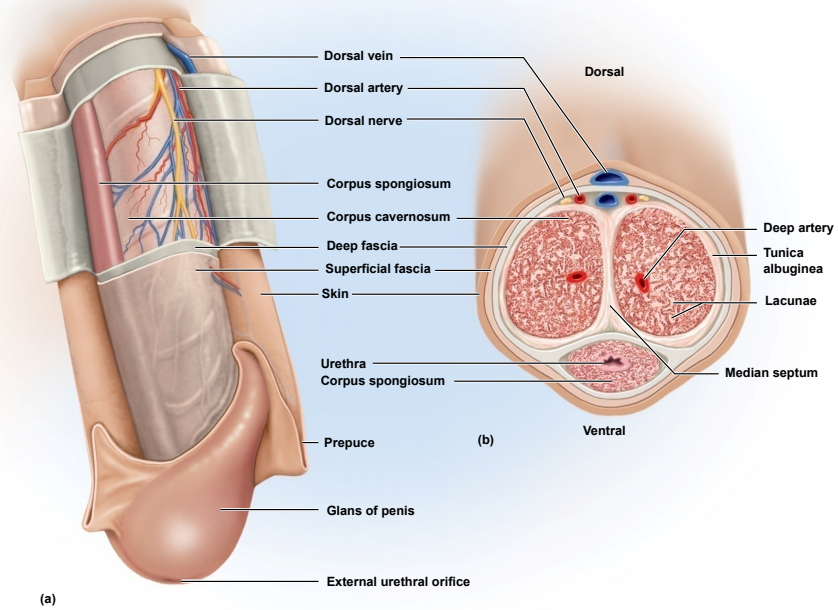

11

Fig. 27.12

Copyright © McGraw-Hill Education. Permission required for reproduction or display.



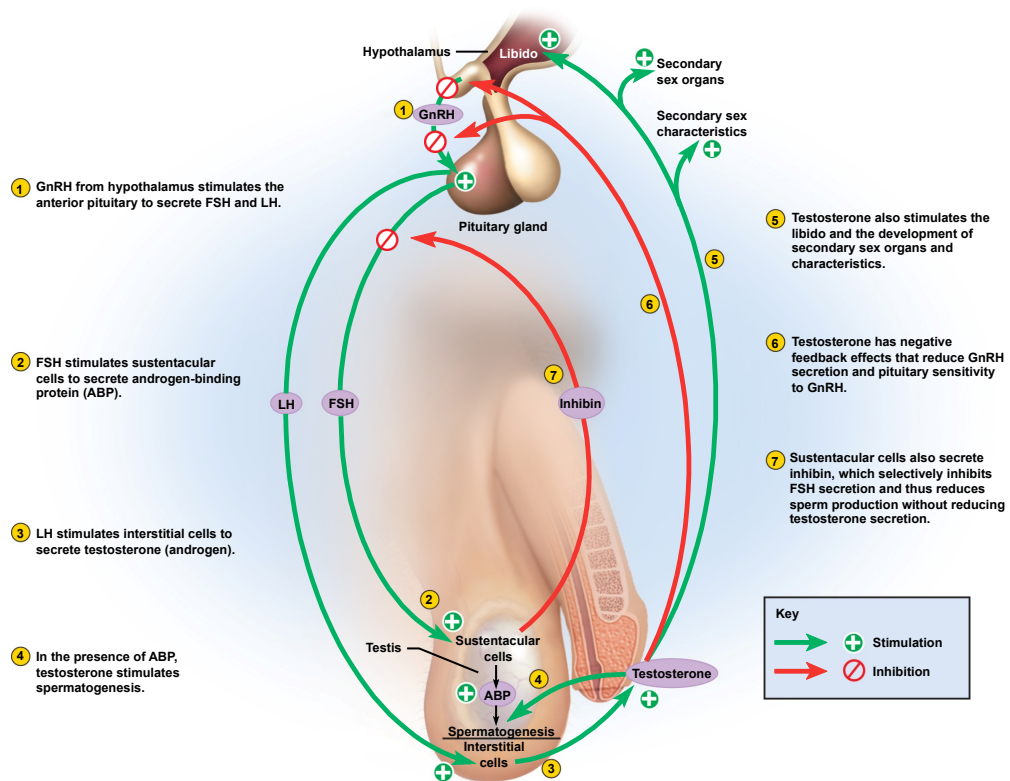

12

Fig. 27.13



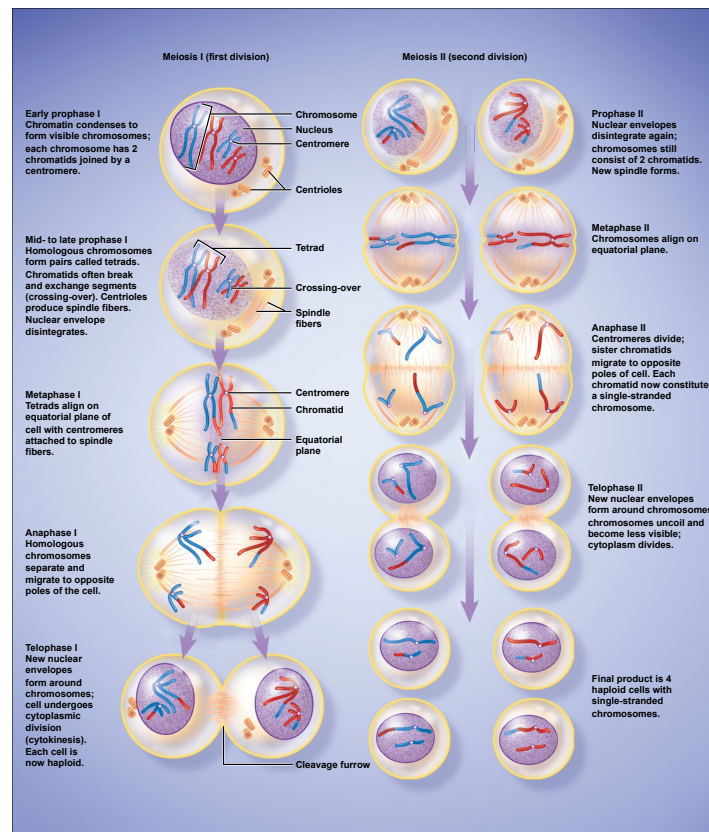

13

Fig. 27.14



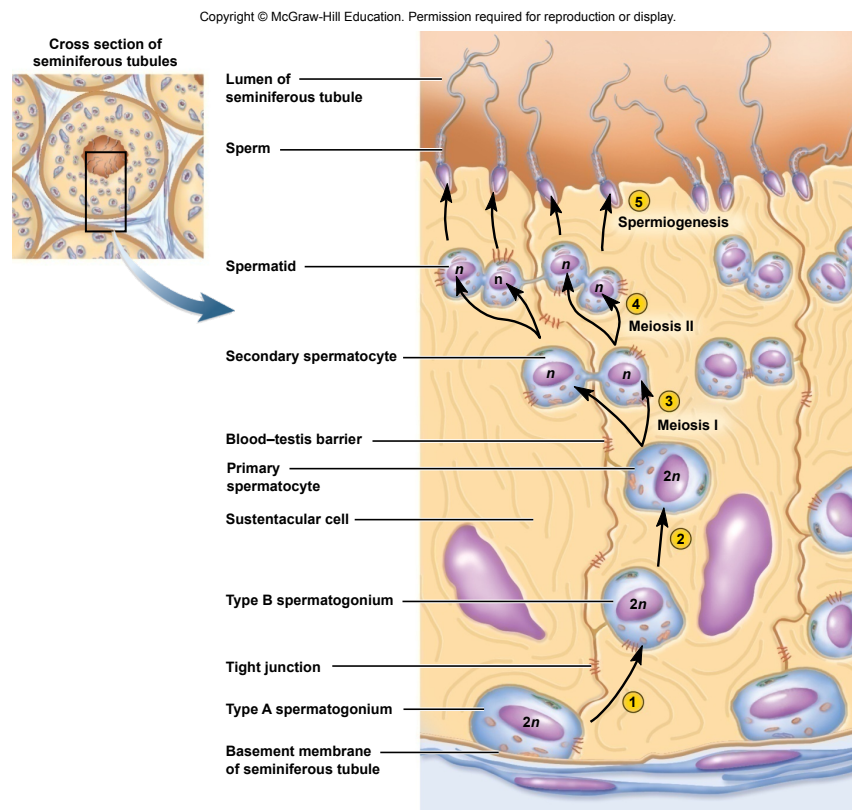

14

Fig. 27.15

Copyright © McGraw-Hill Education. Permission required for reproduction or display.



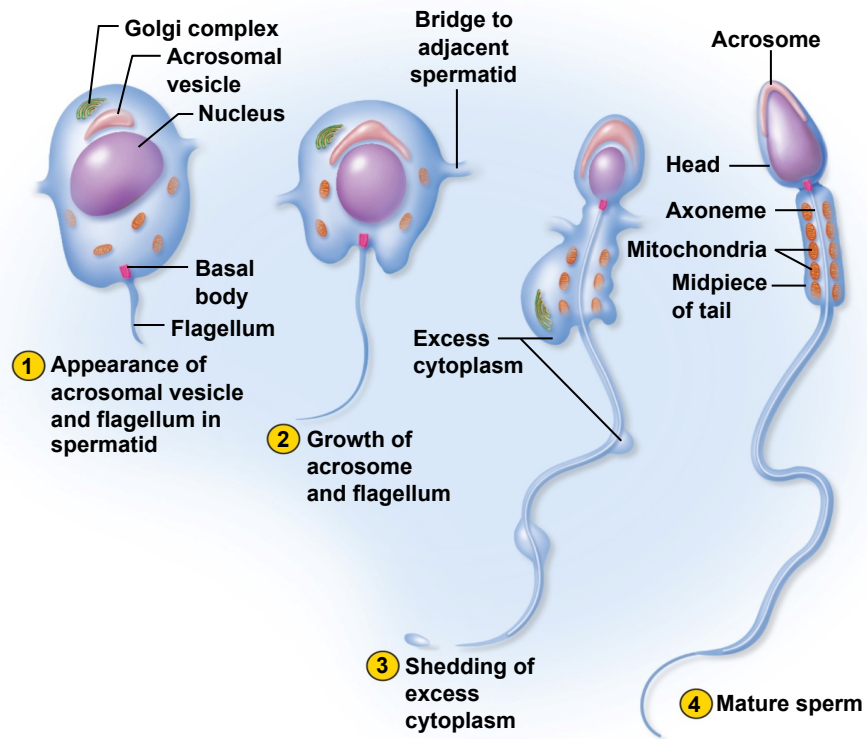

15

Fig. 27.16

Copyright © McGraw-Hill Education. Permission required for reproduction or display.

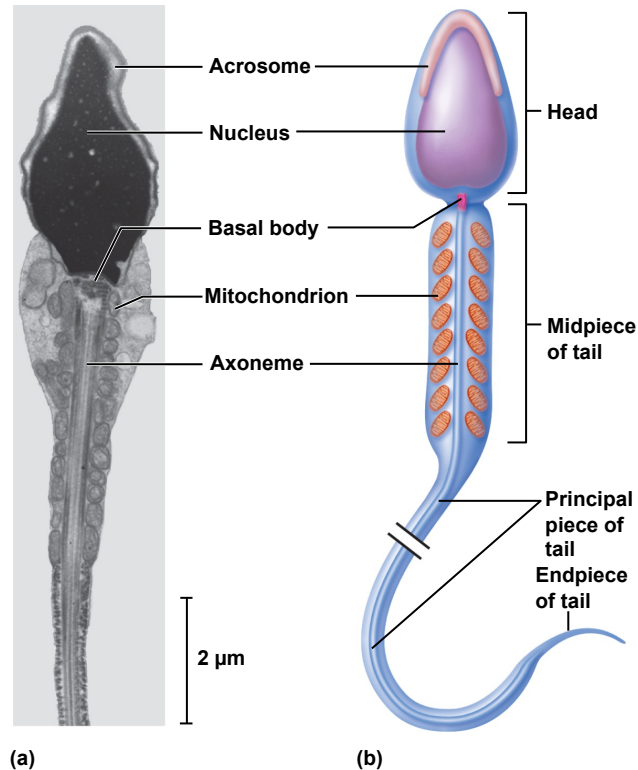

a: ©David Phillips/Visuals Unlimited

16

Fig. 27.17

Copyright © McGraw-Hill Education. Permission required for reproduction or display.



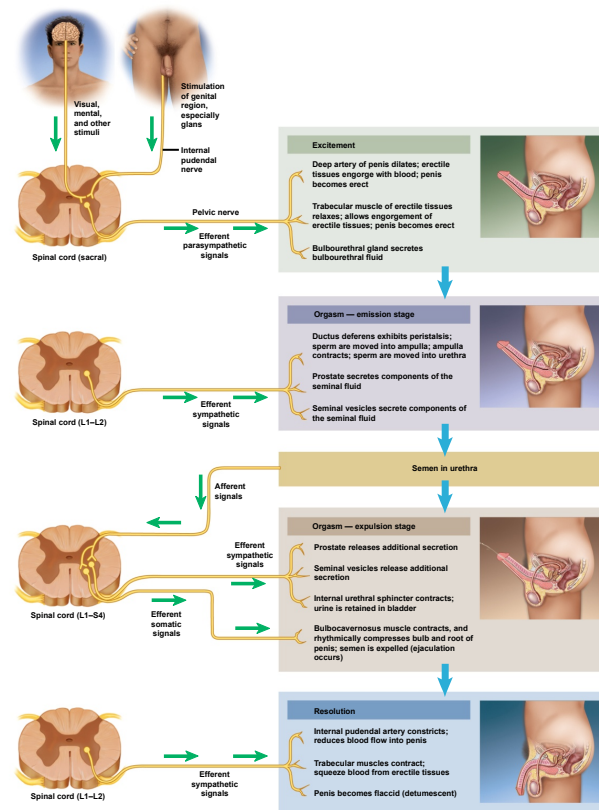

17

Fig. 27.18

Copyright © McGraw-Hill Education. Permission required for reproduction or display.



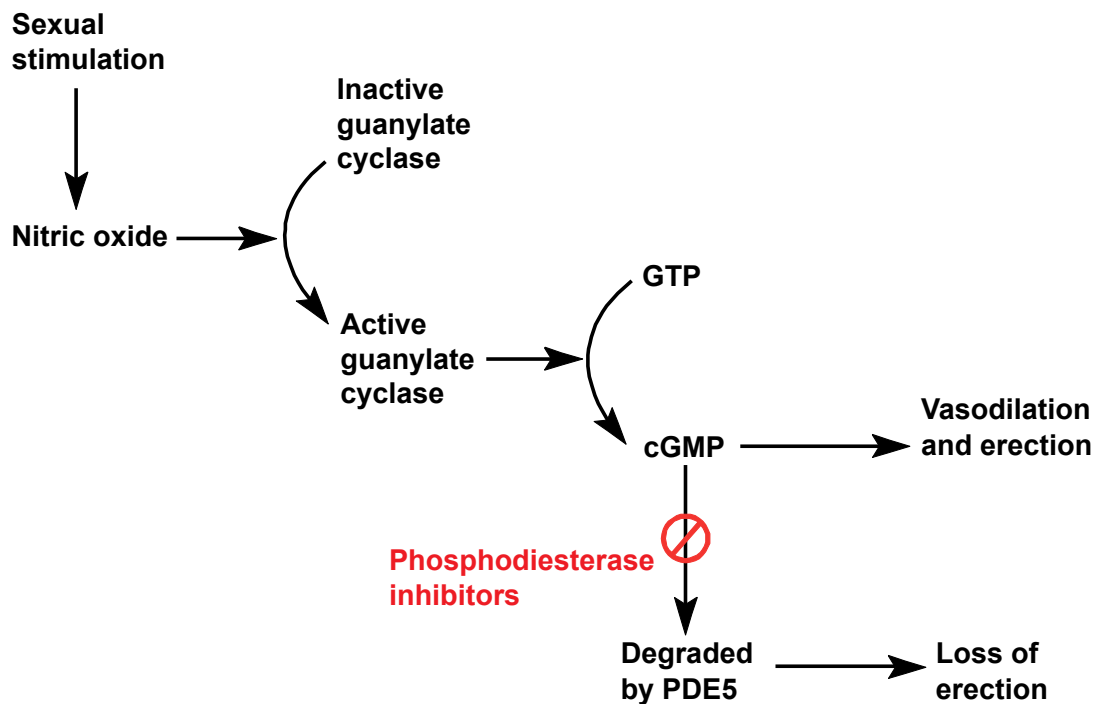

18